



71M with posterolateral elbow pain x10 mo.
No injury or surgery.

Ruri Lee

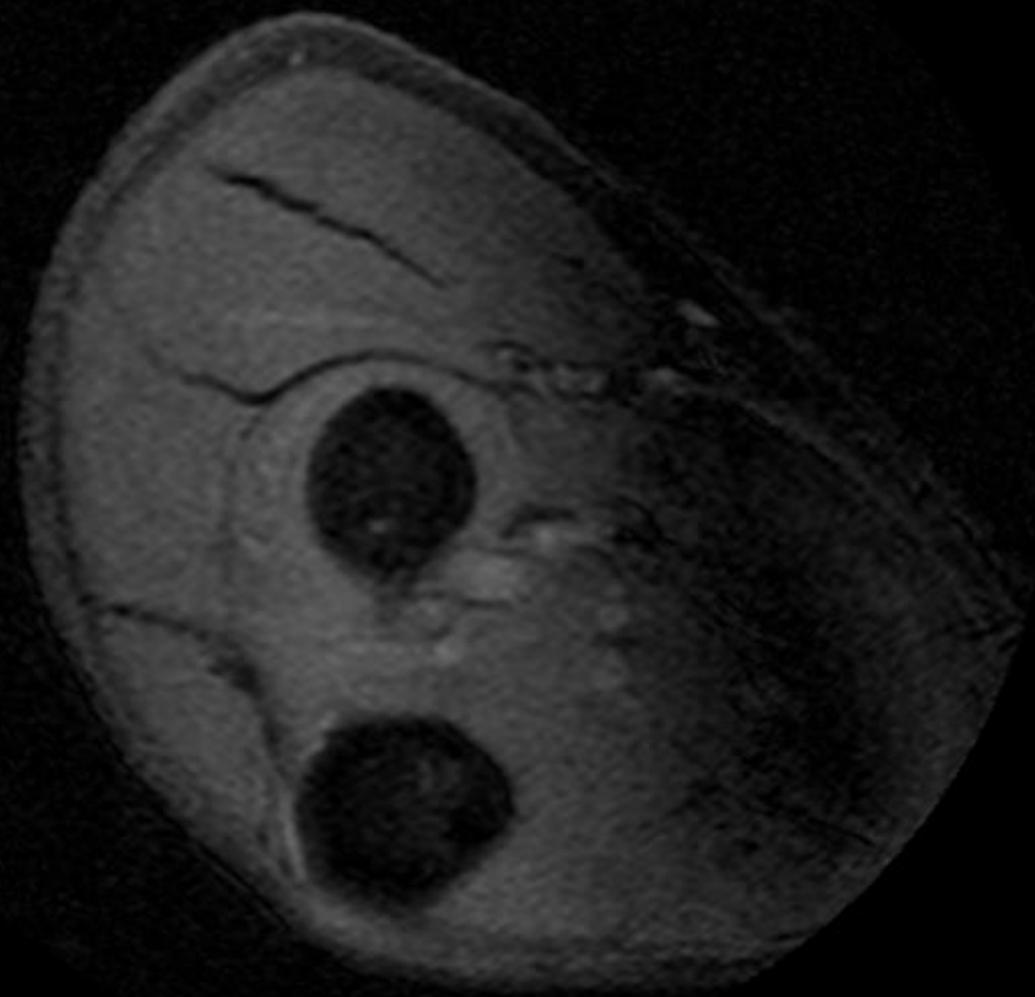

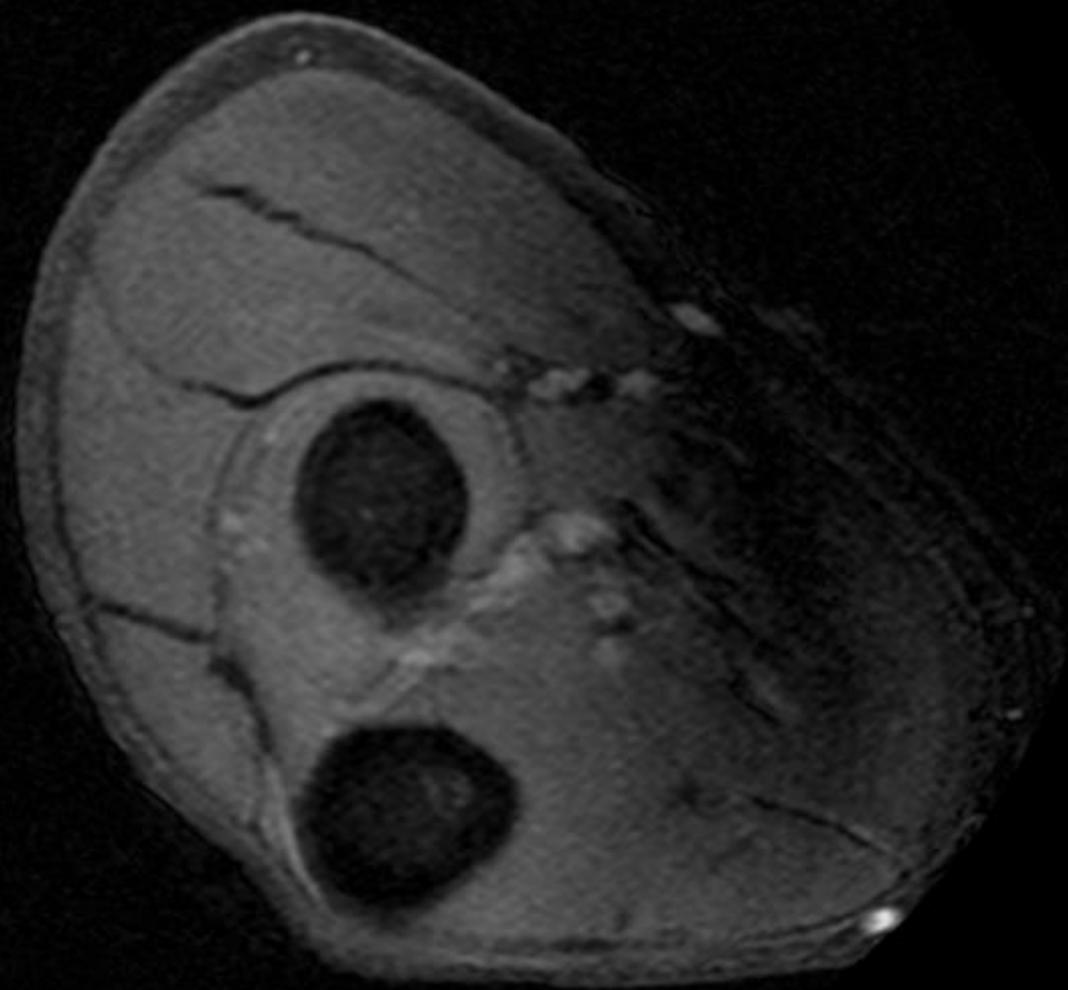

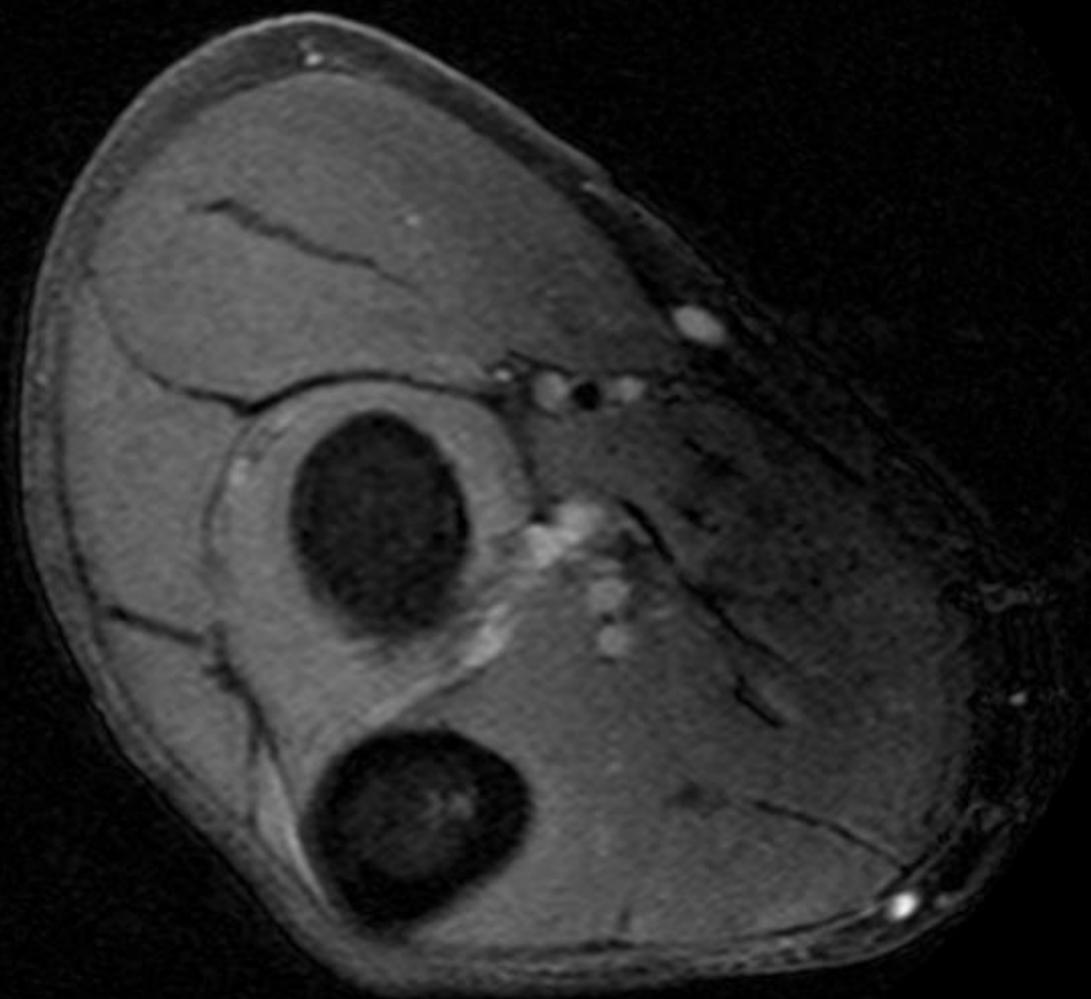

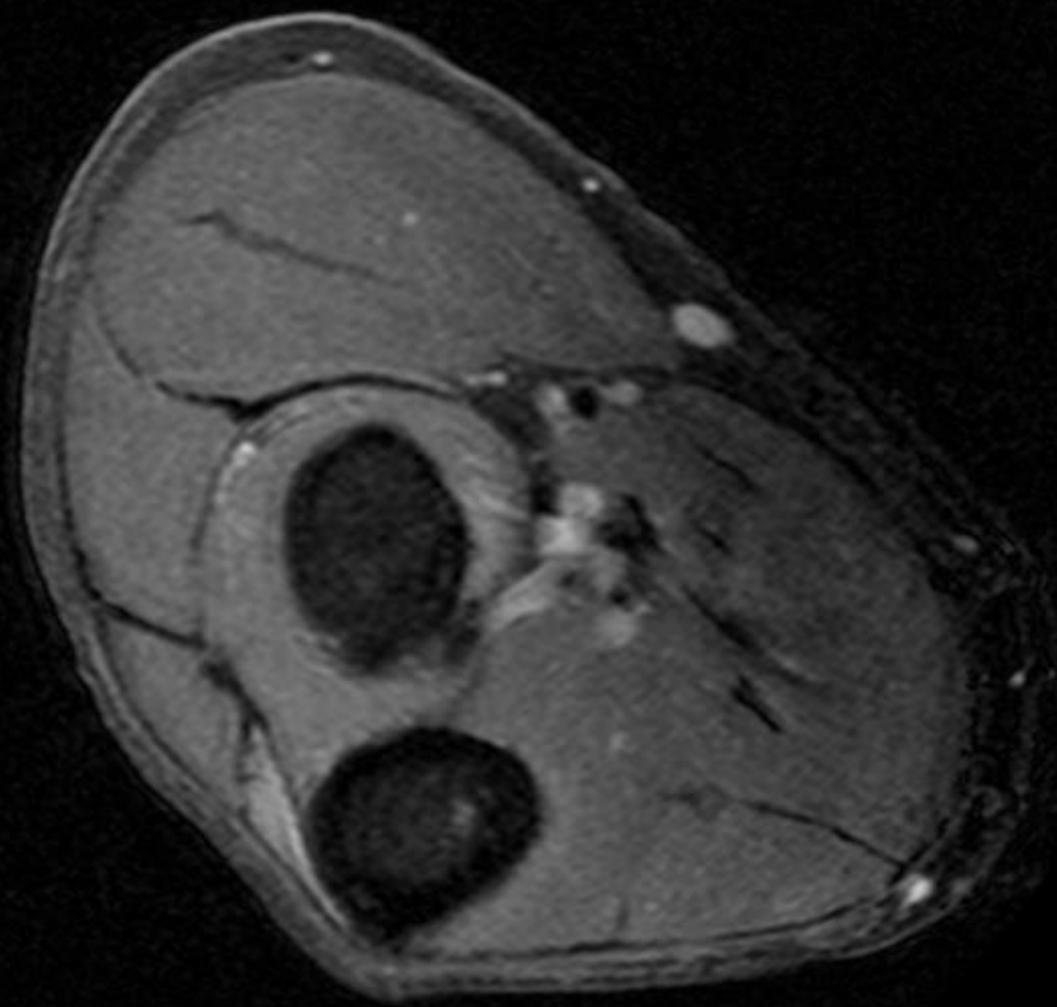

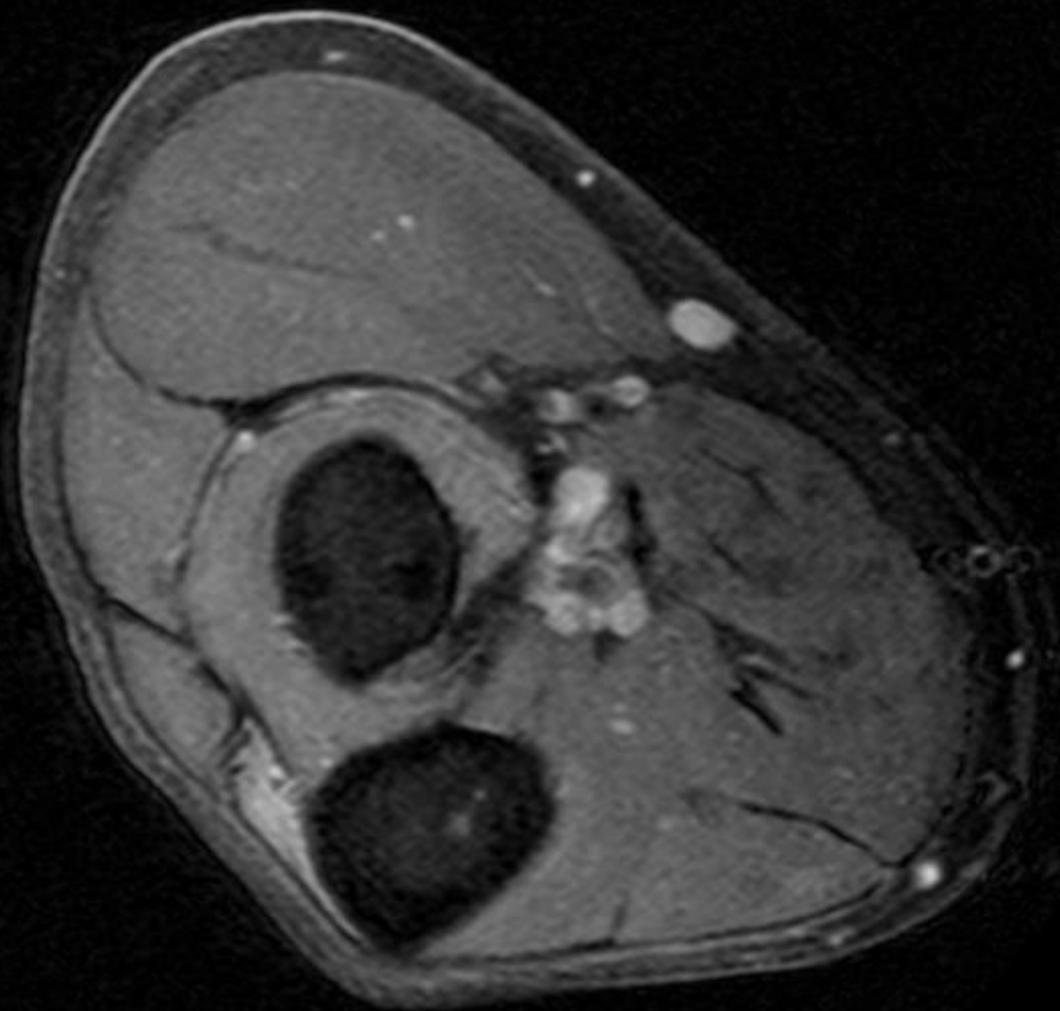

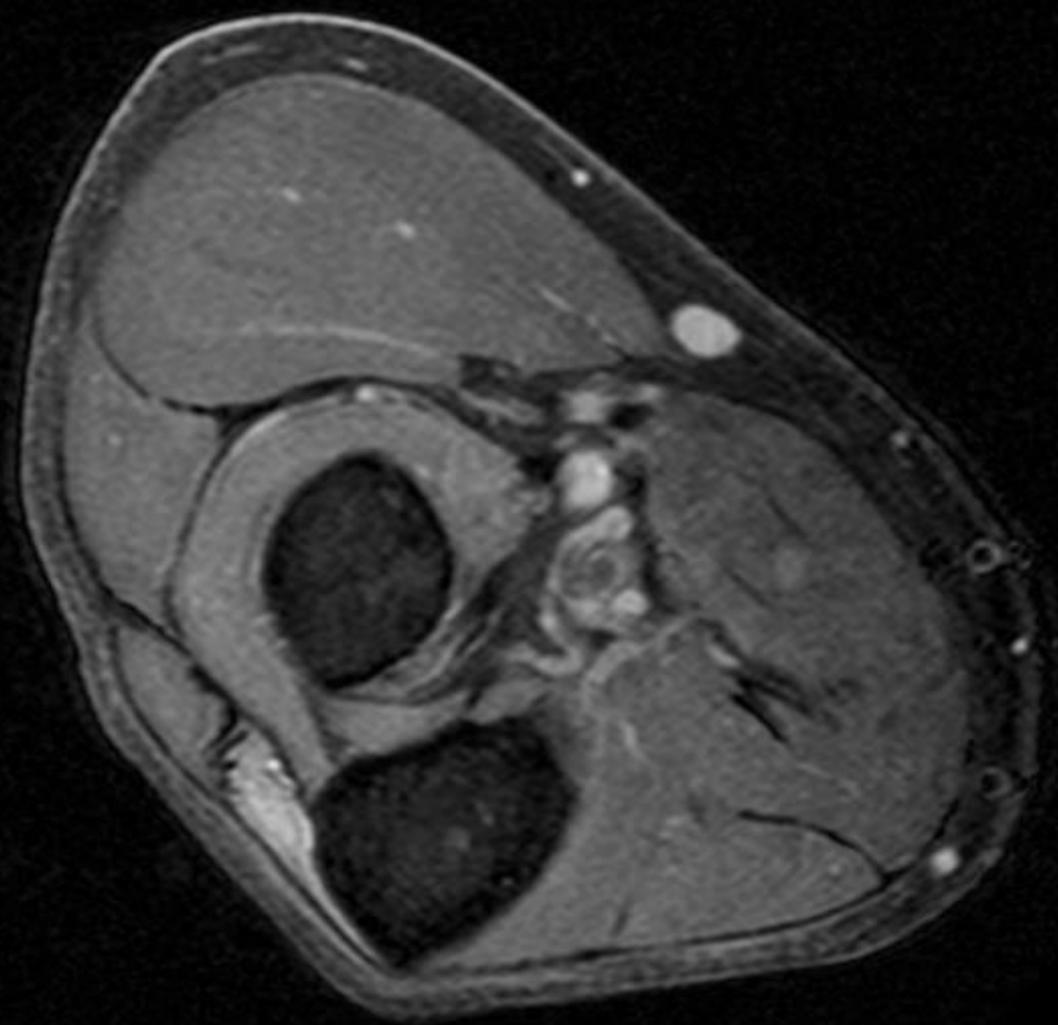

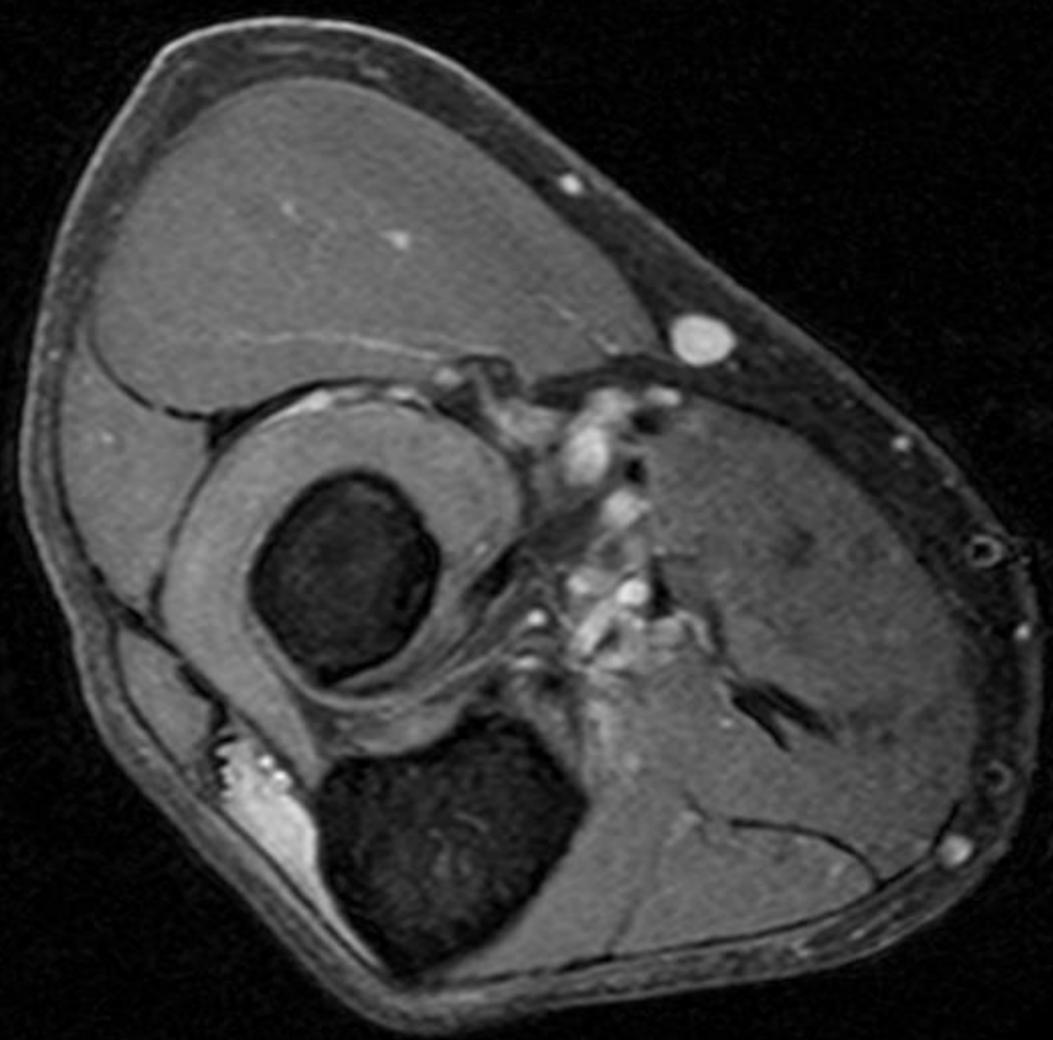

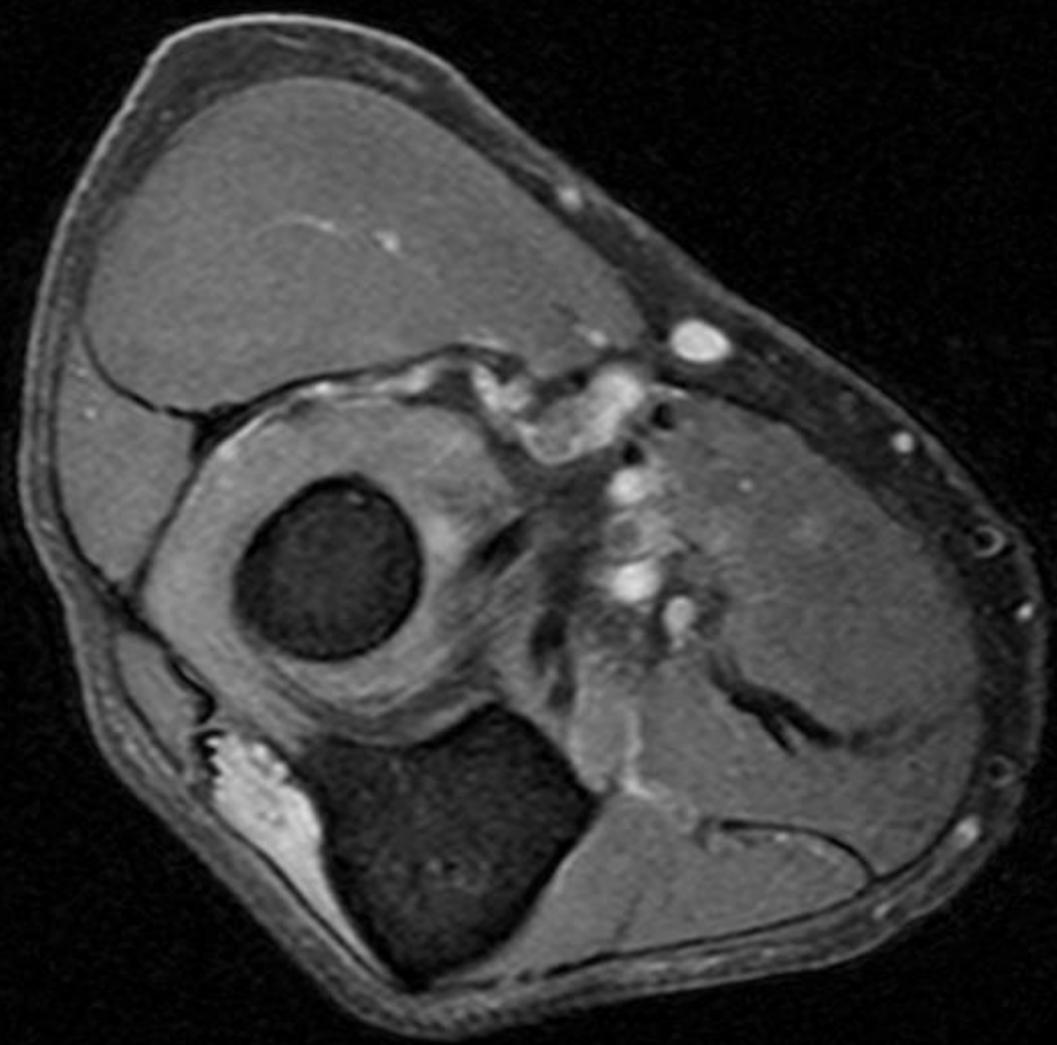

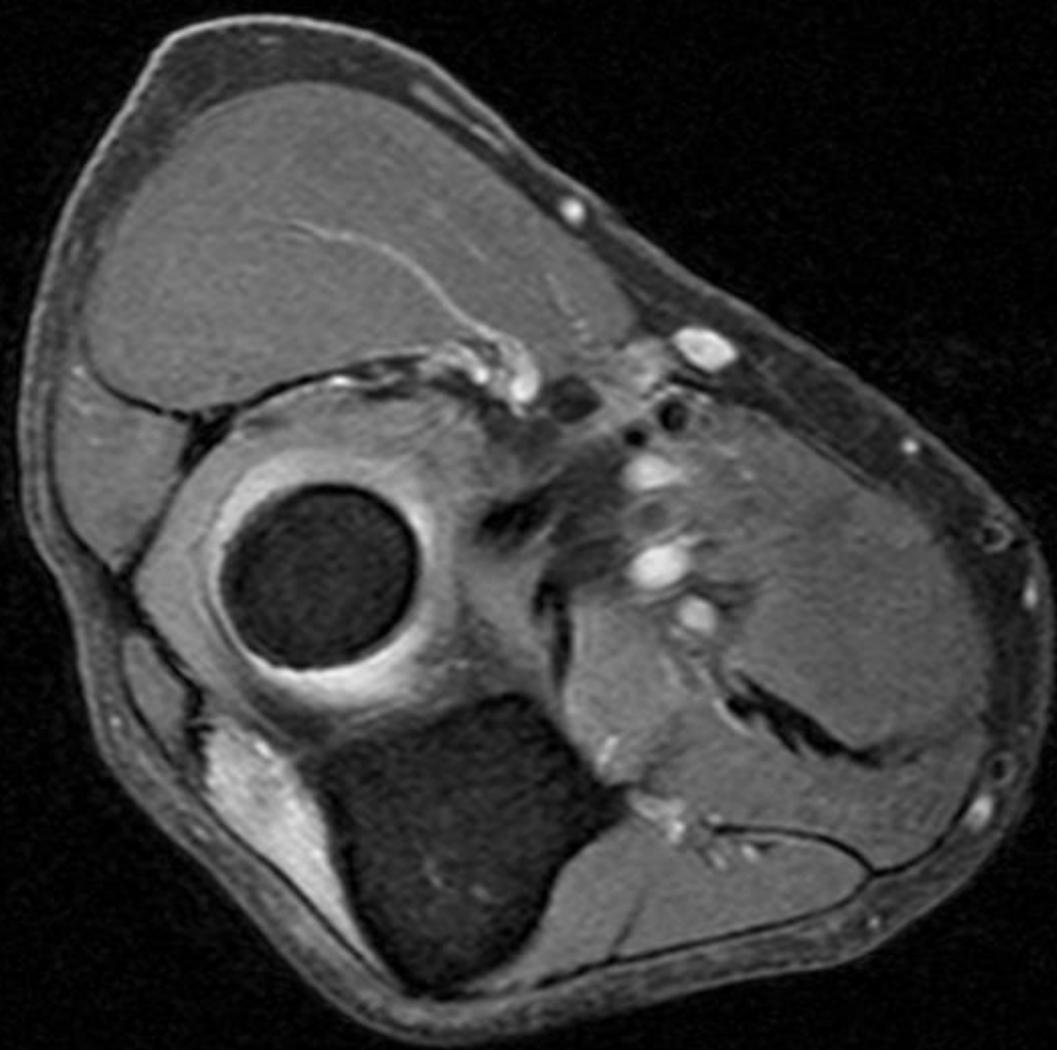

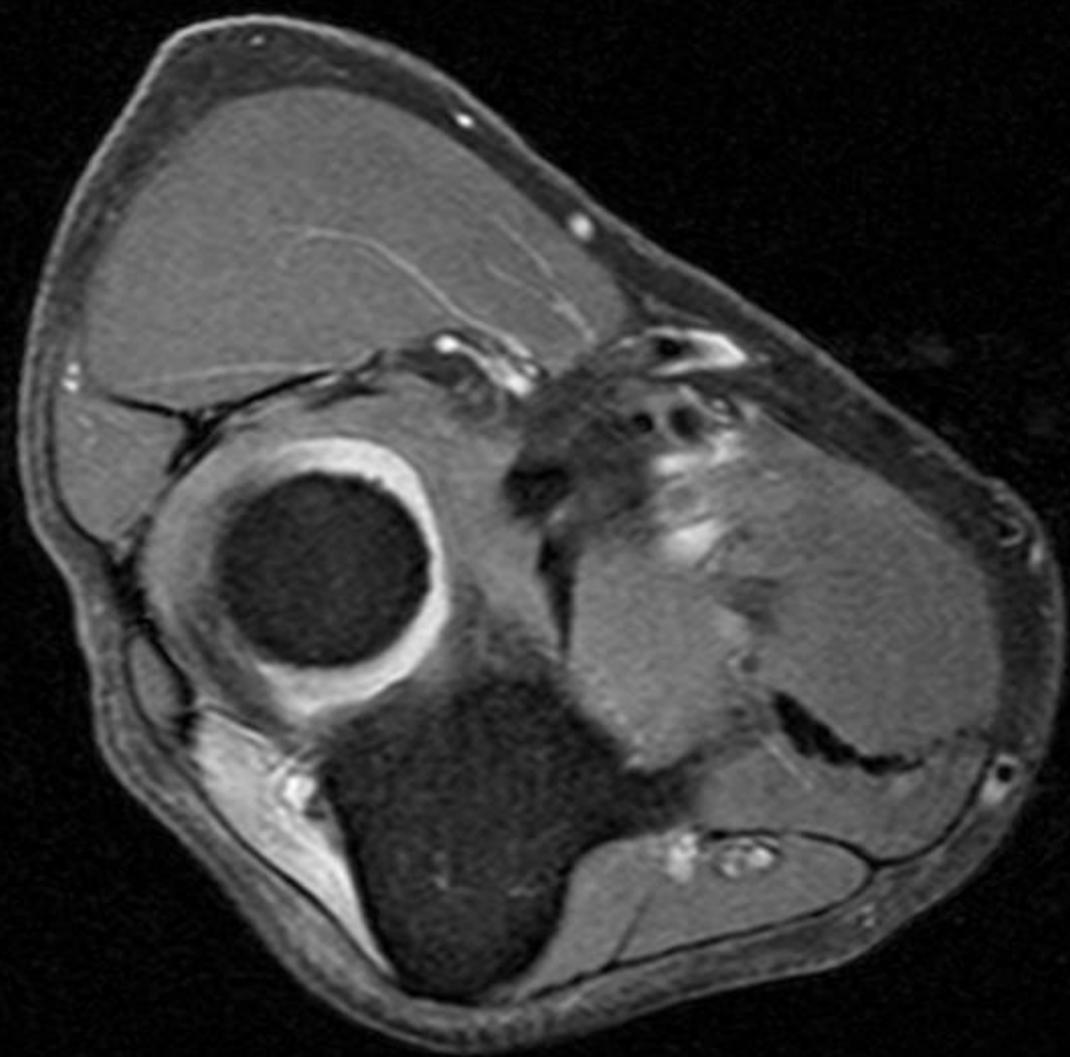

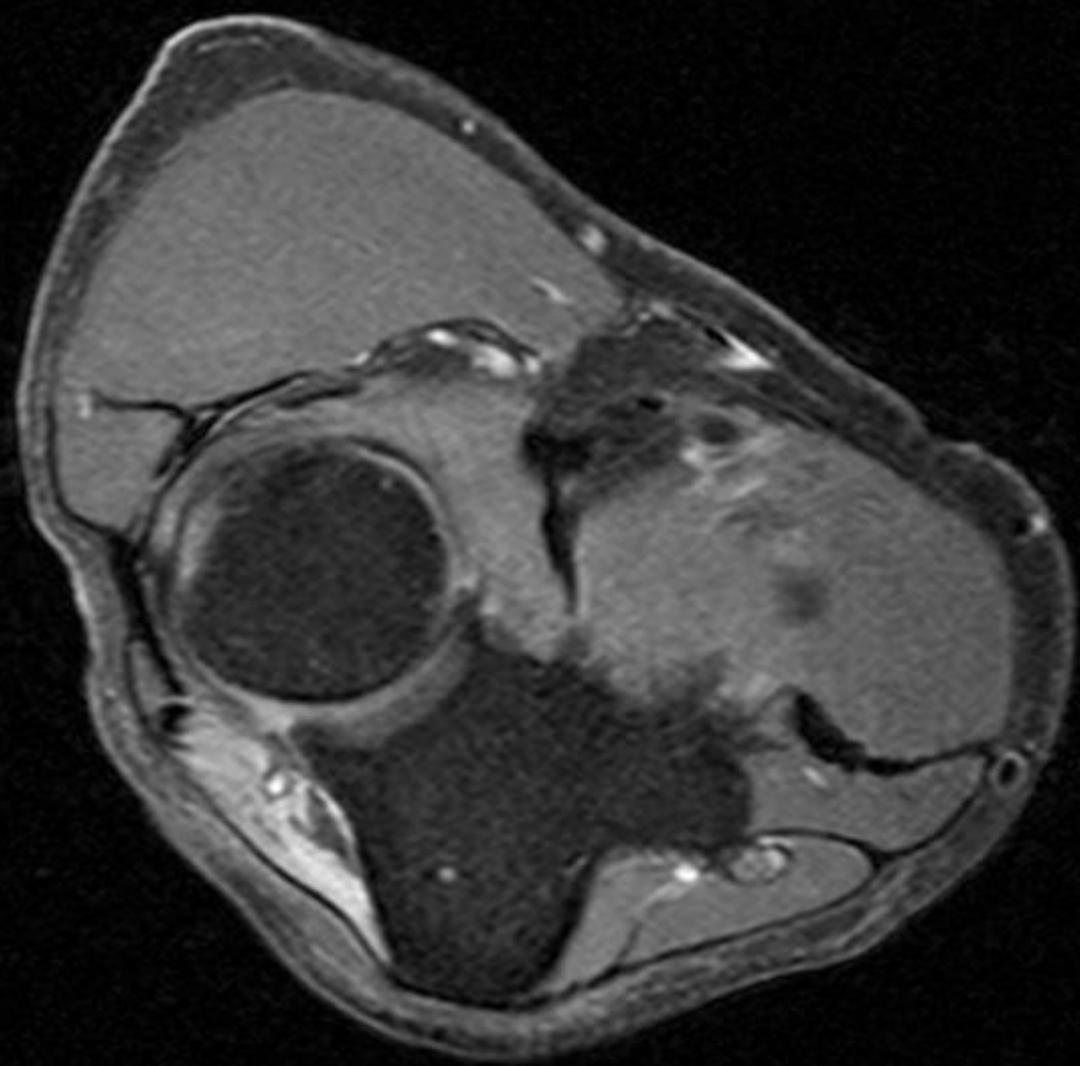

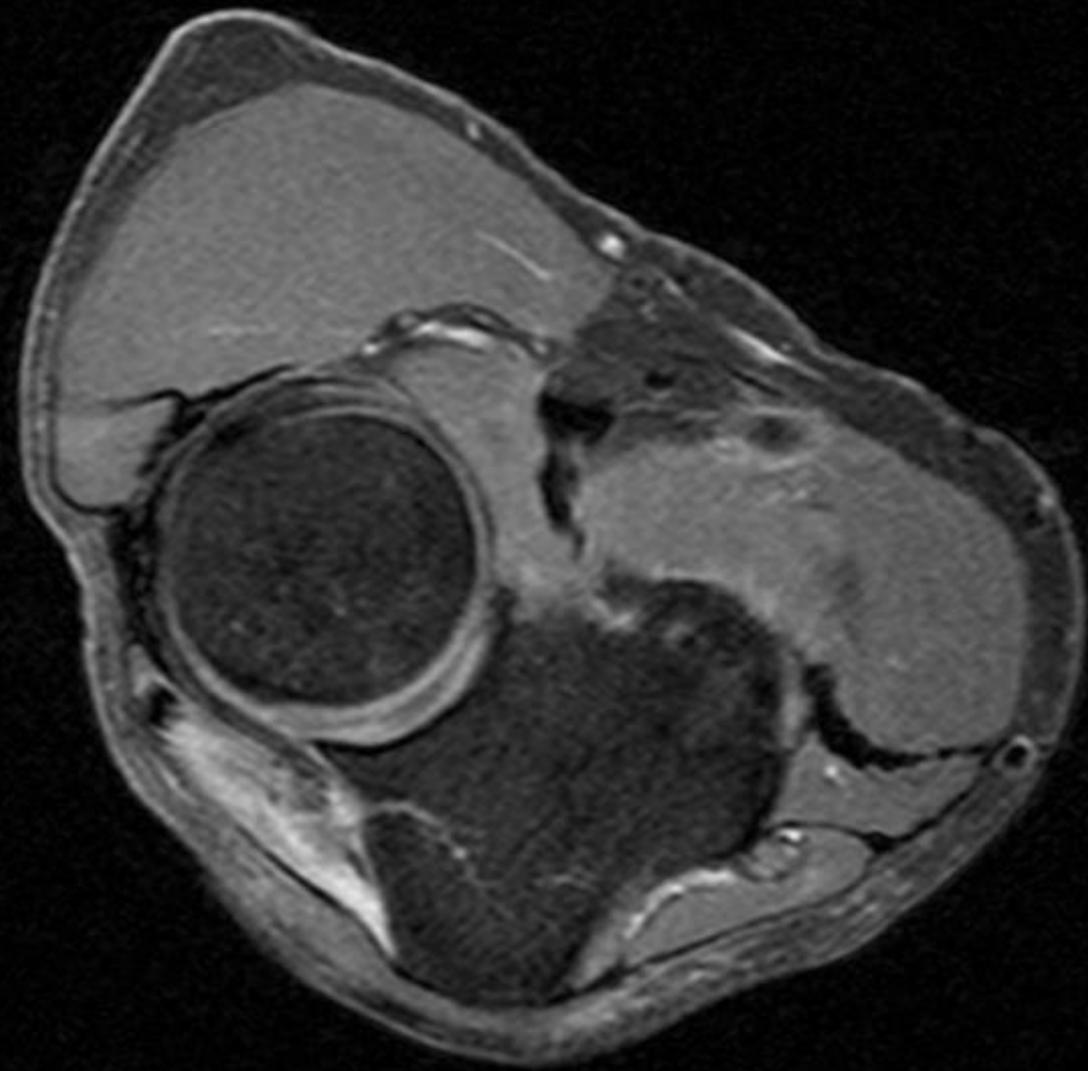

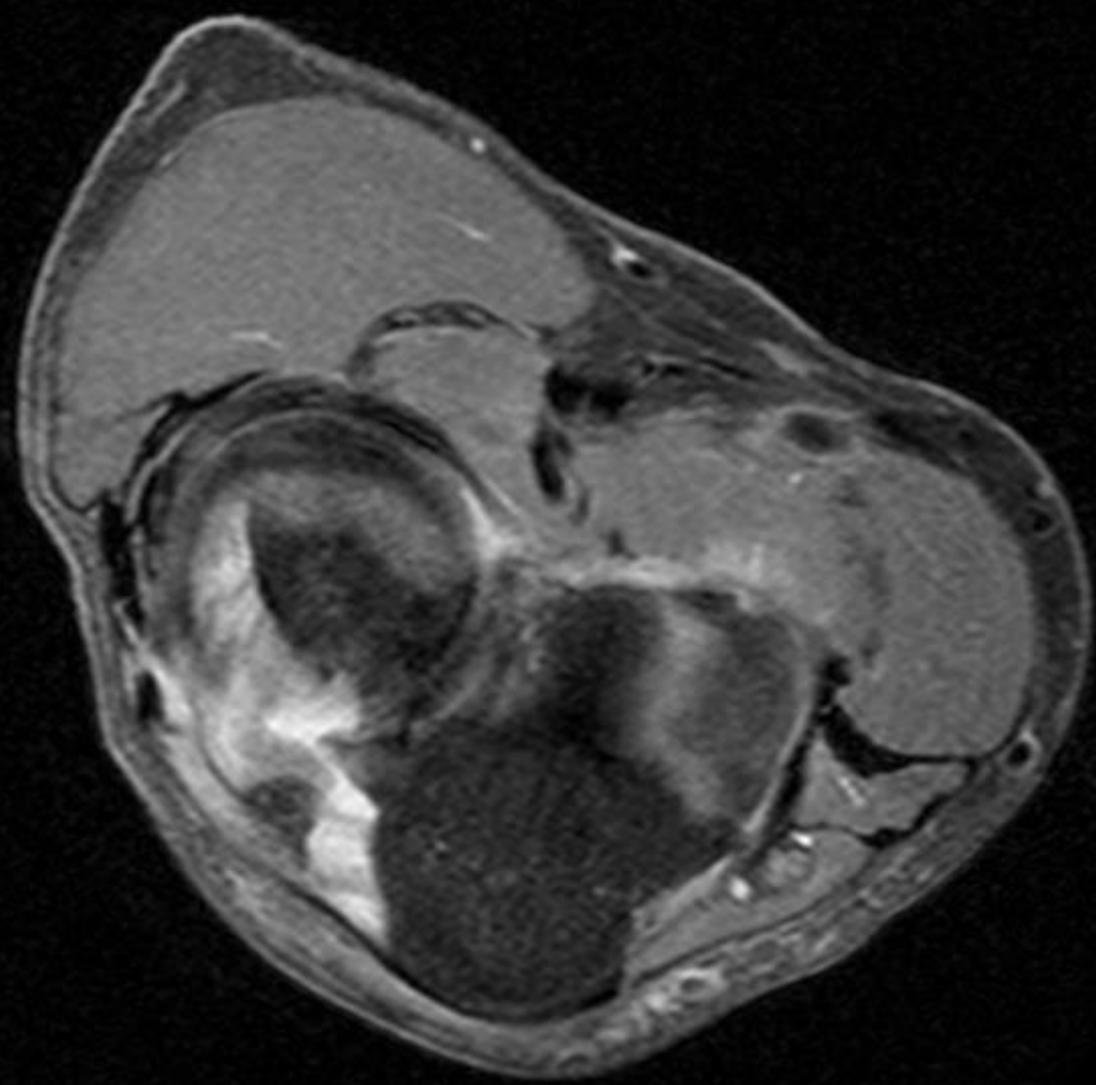

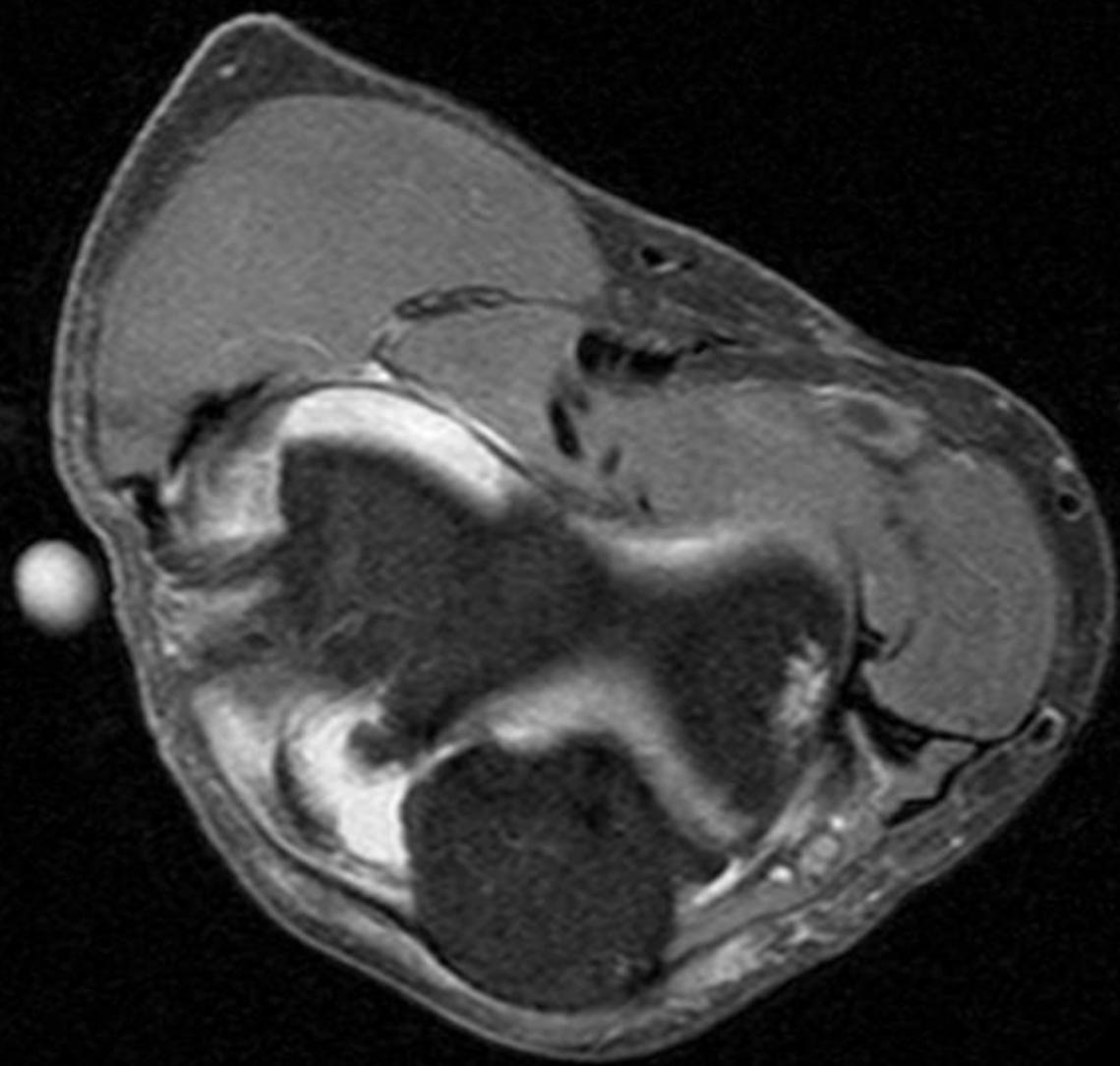

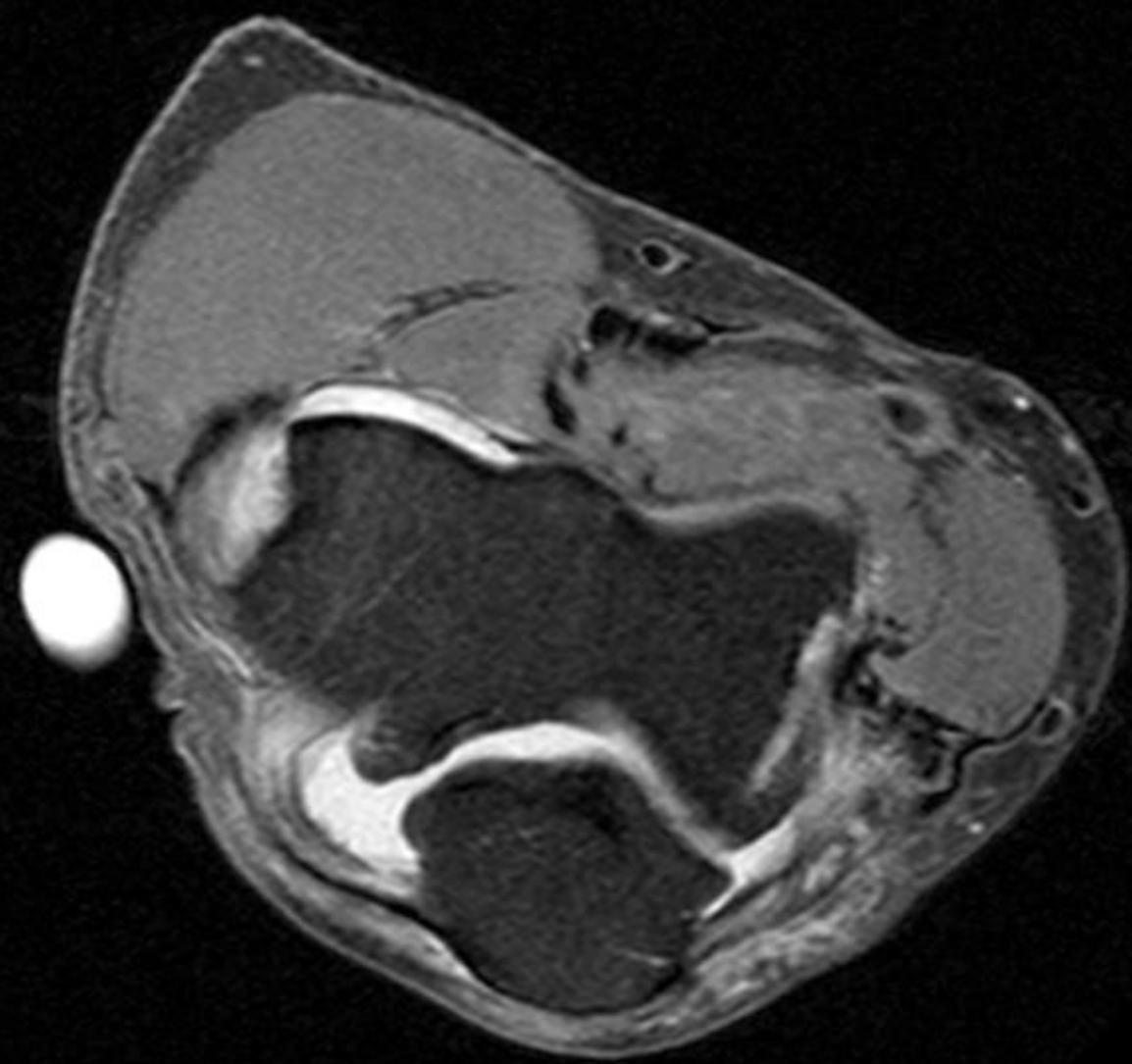

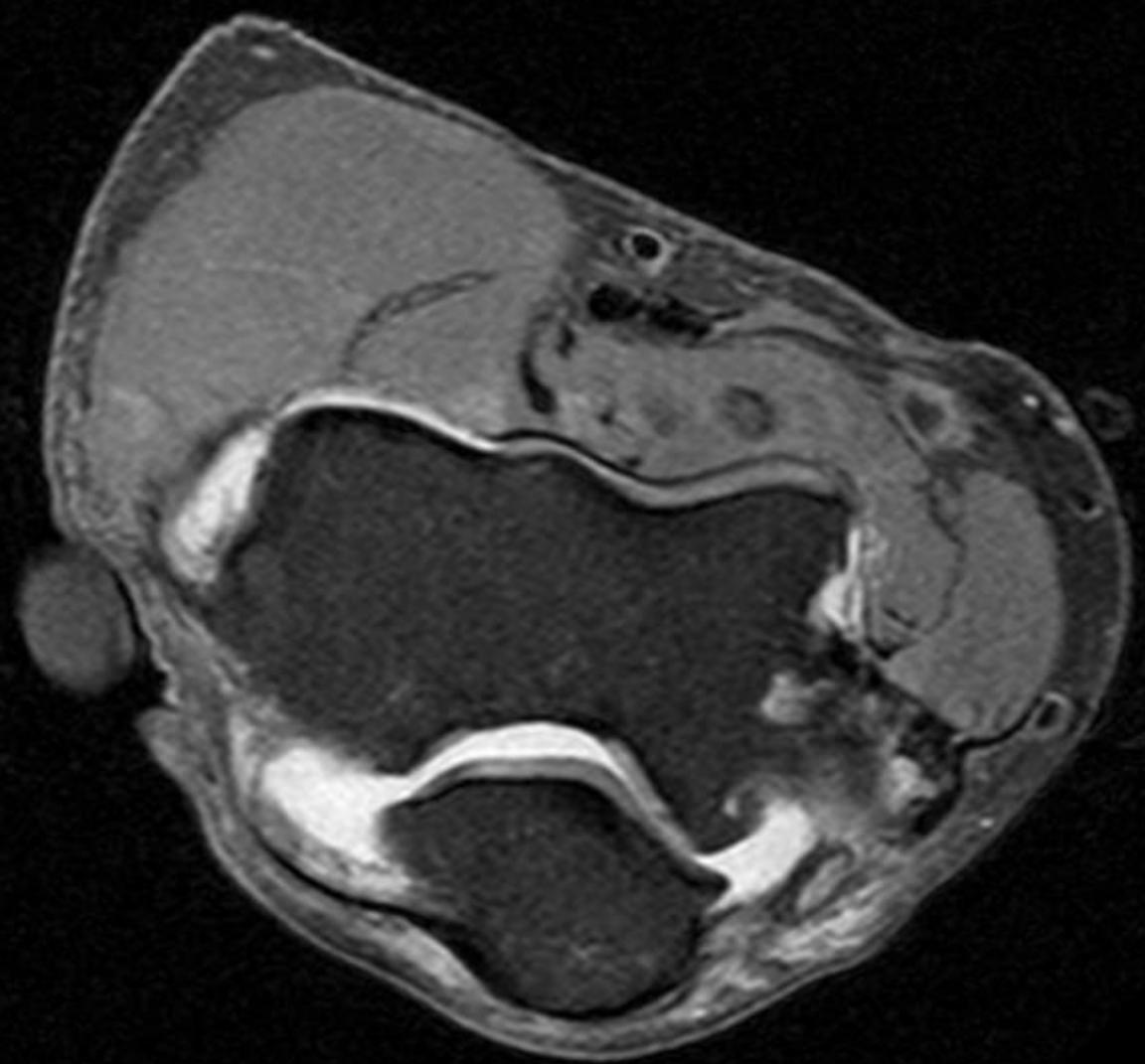

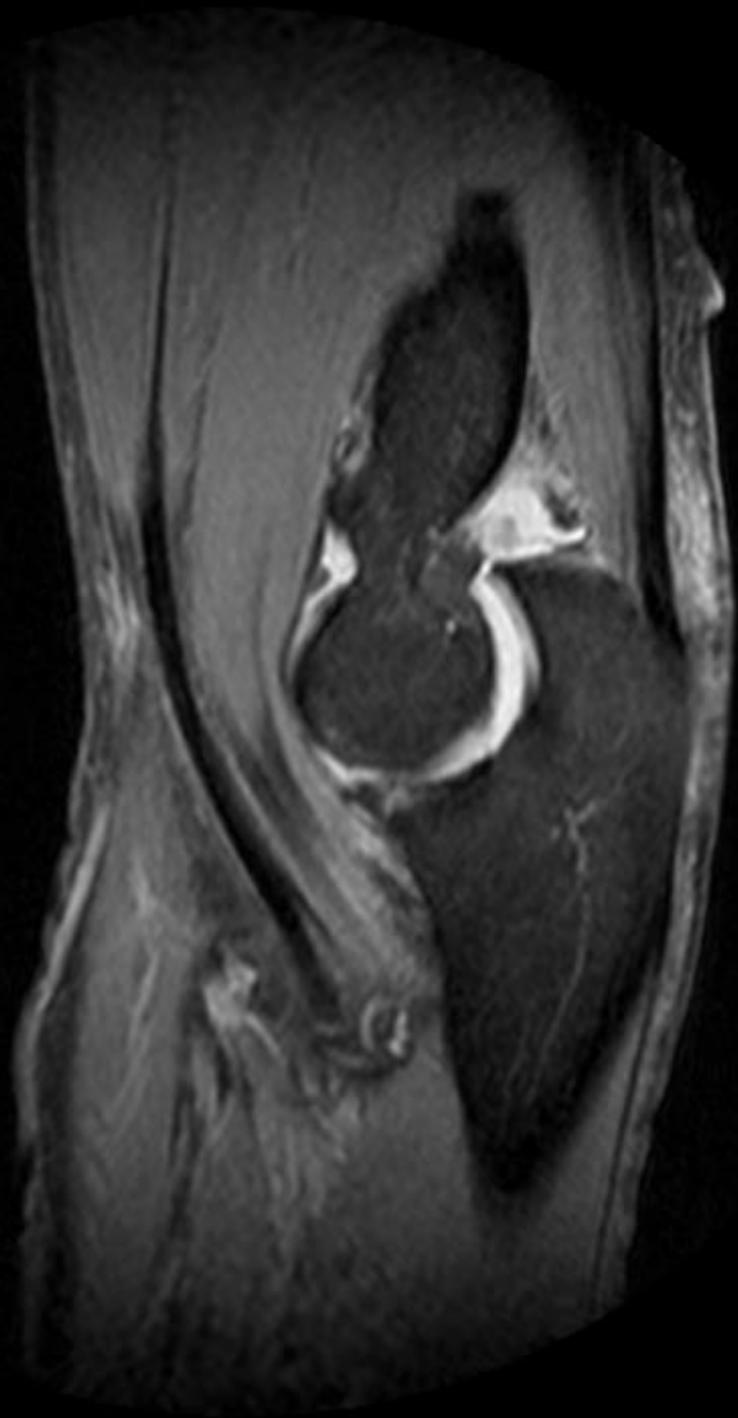

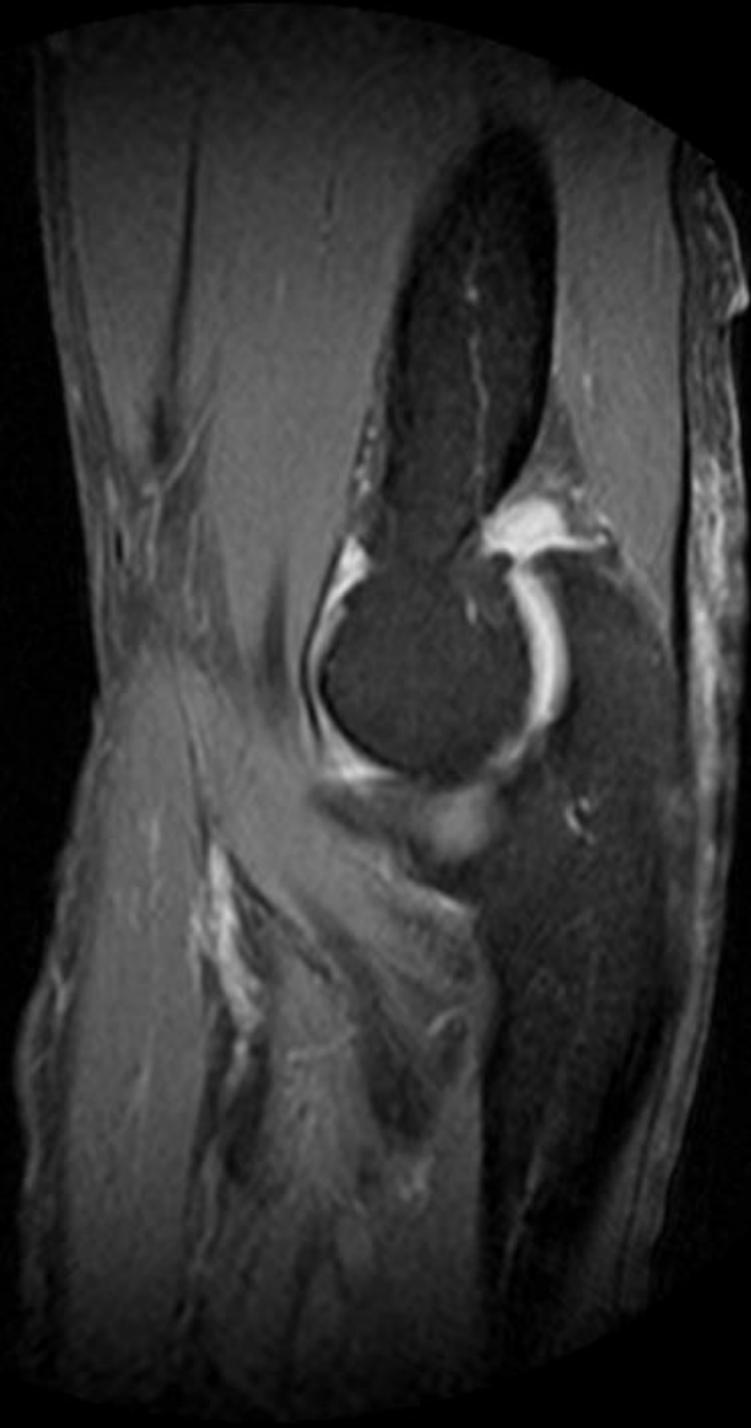

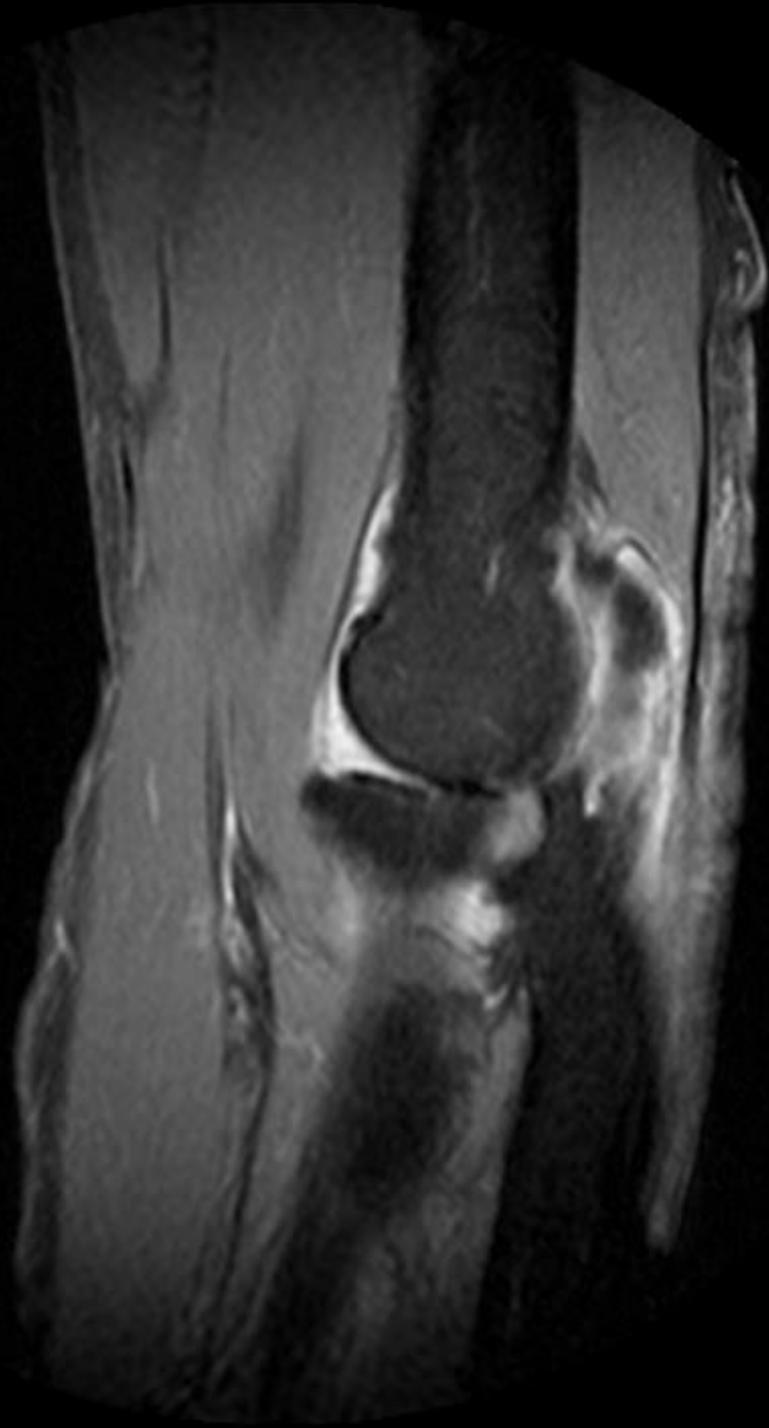

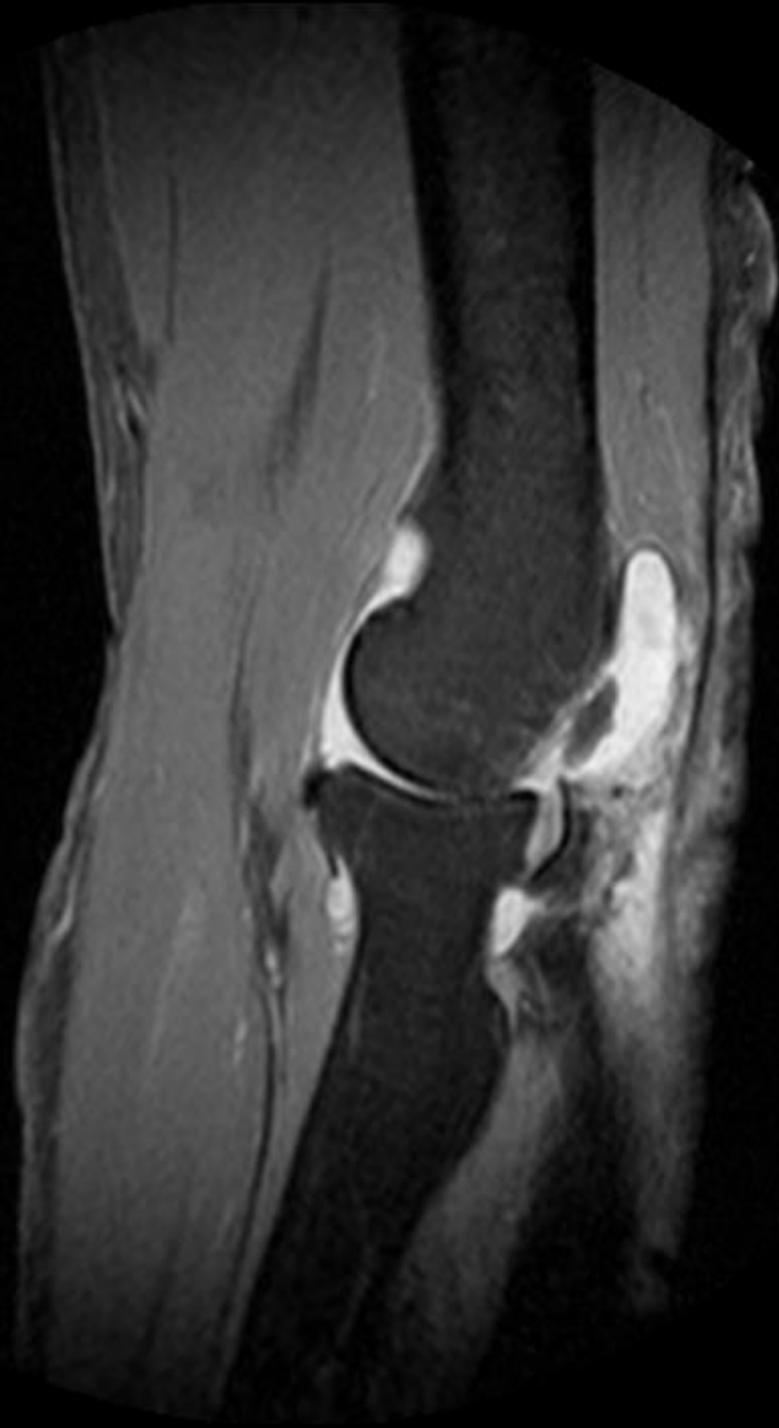

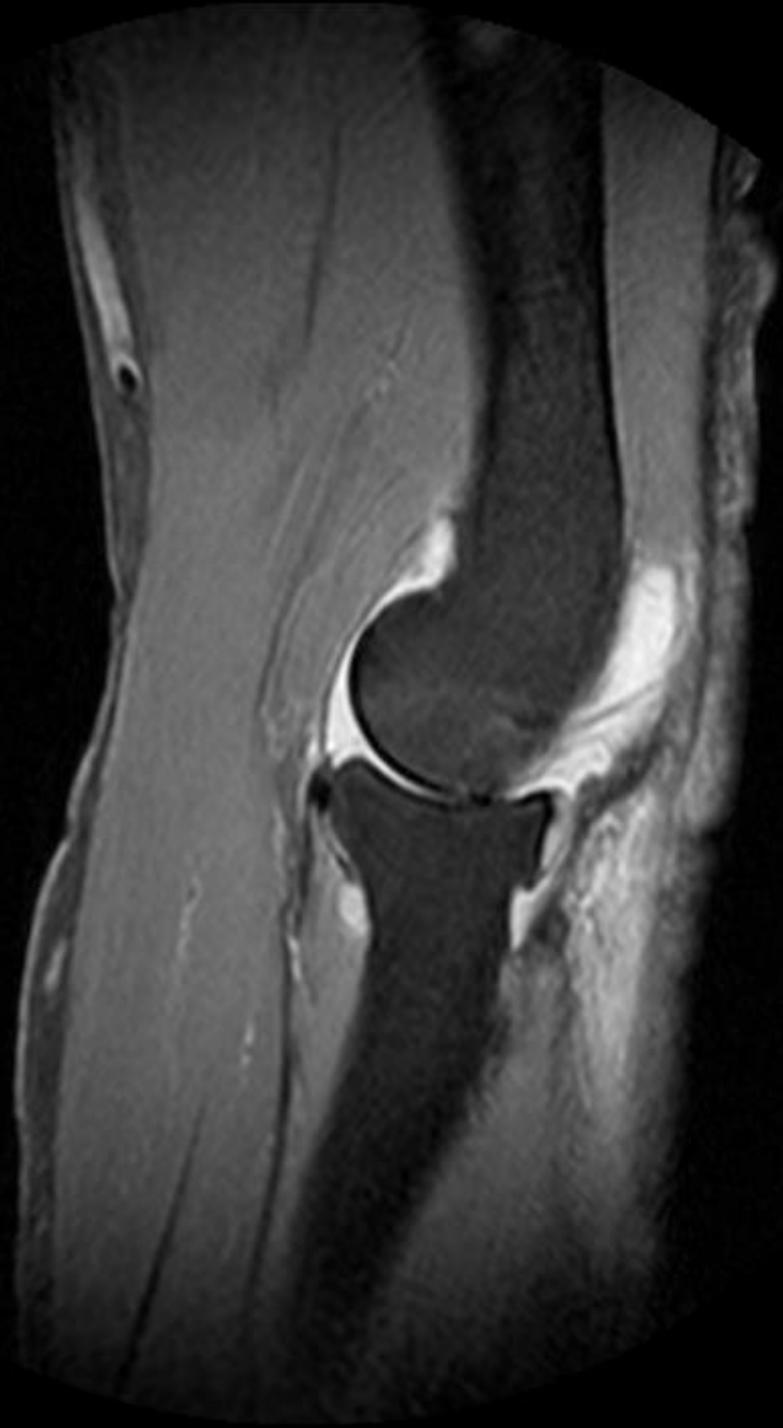

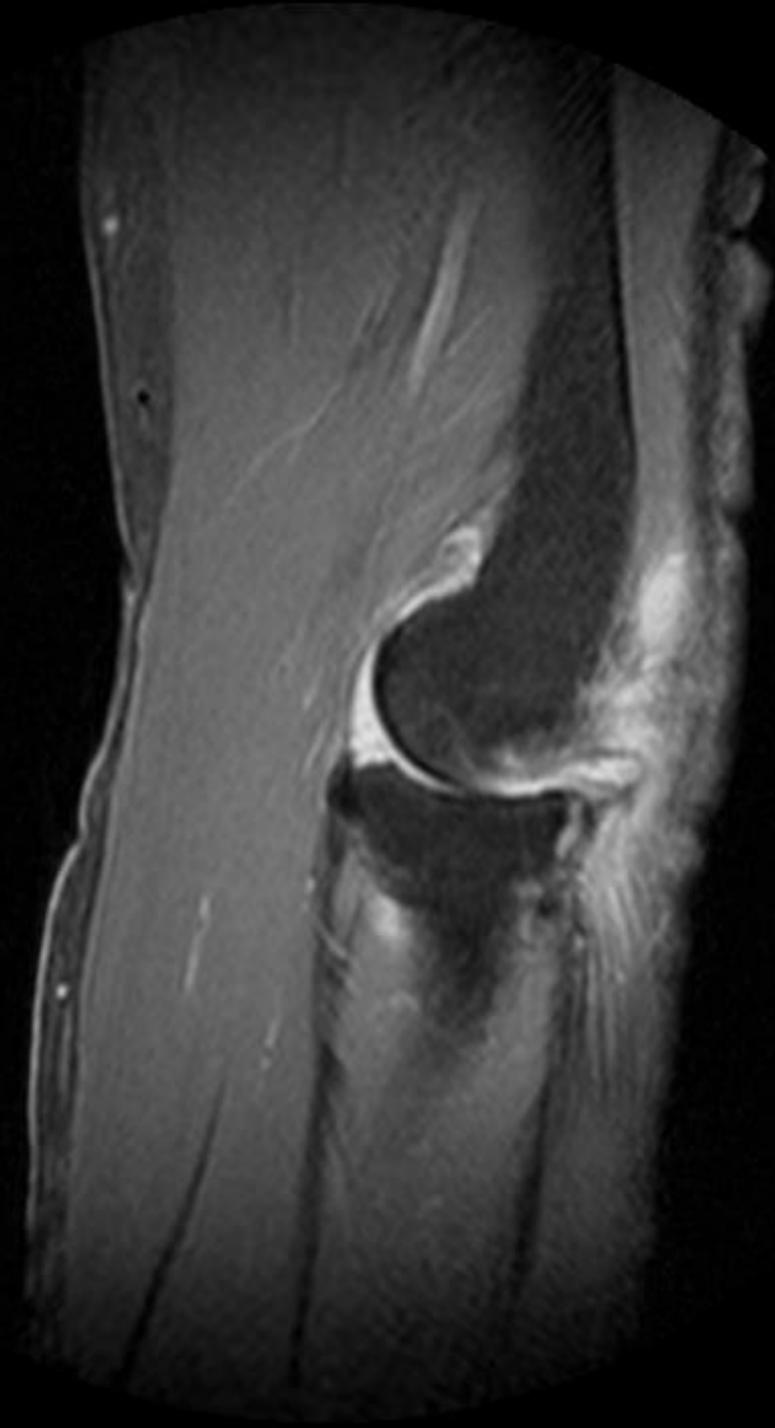

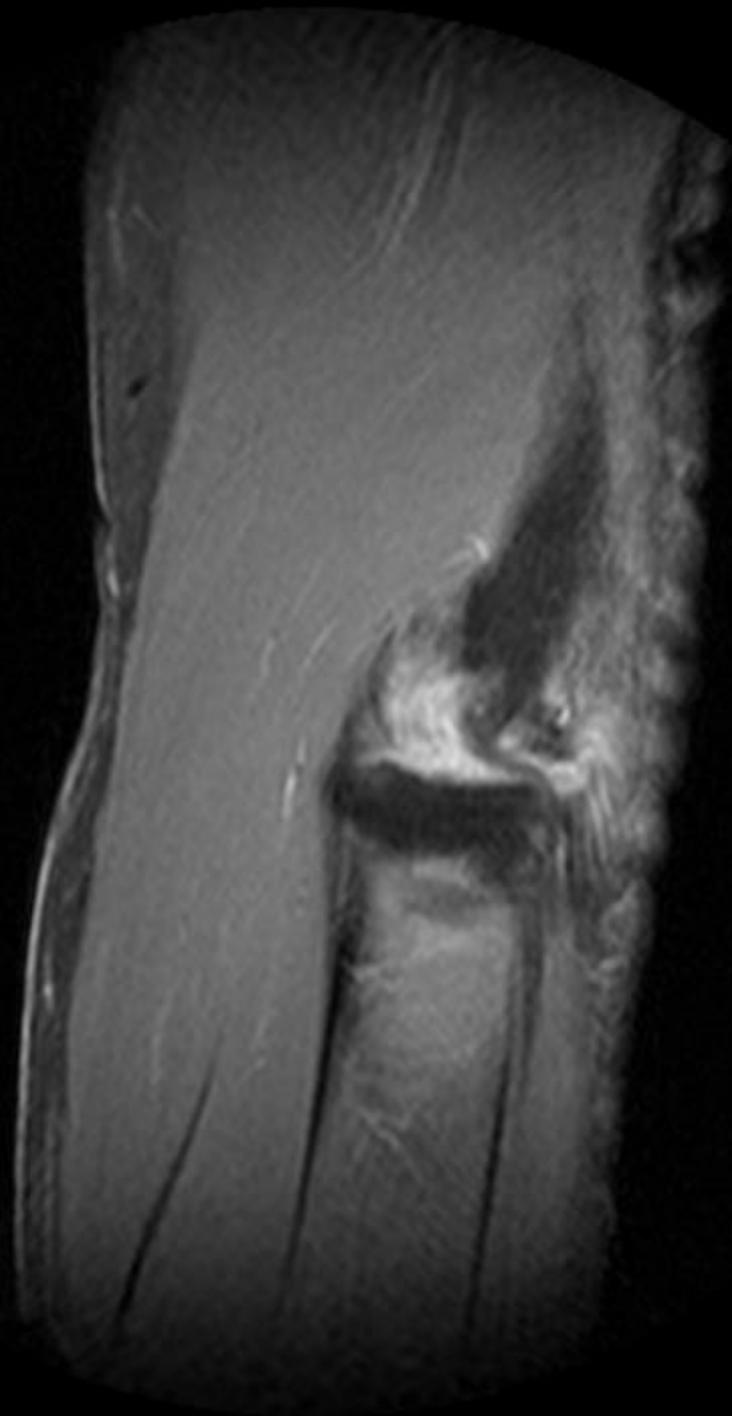

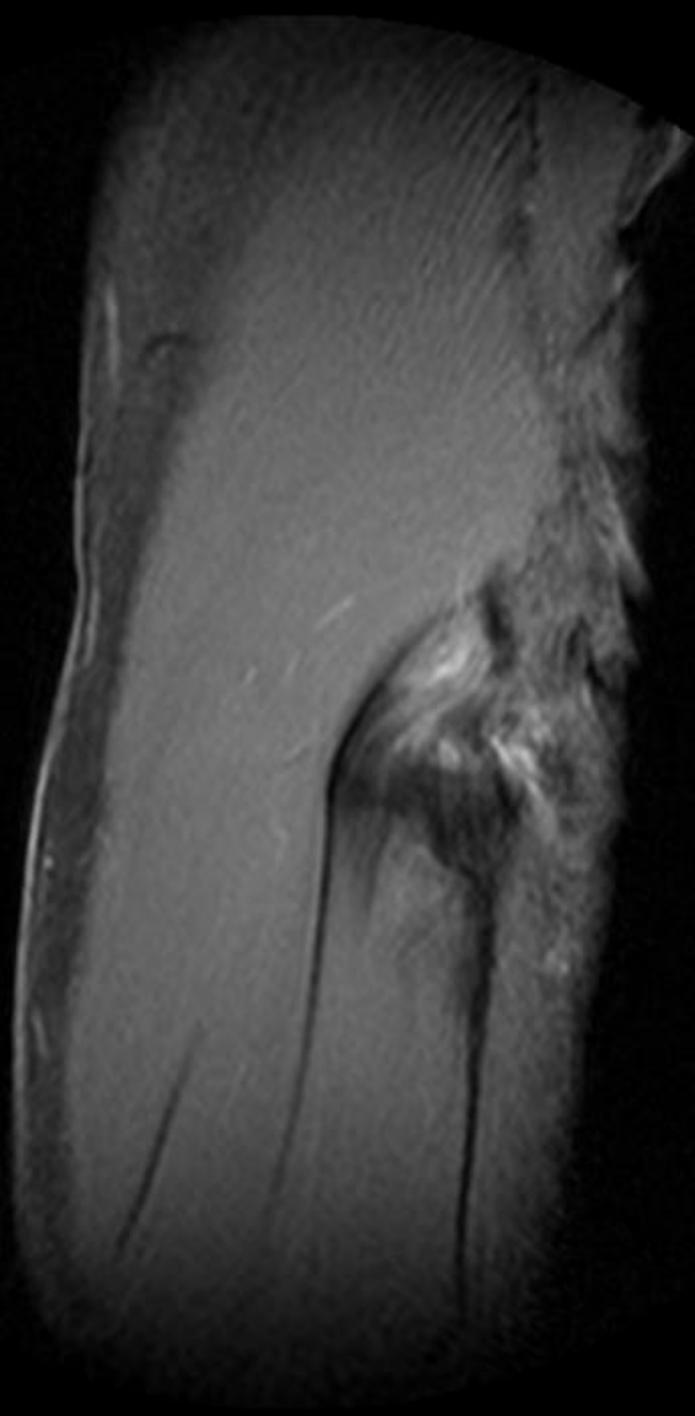

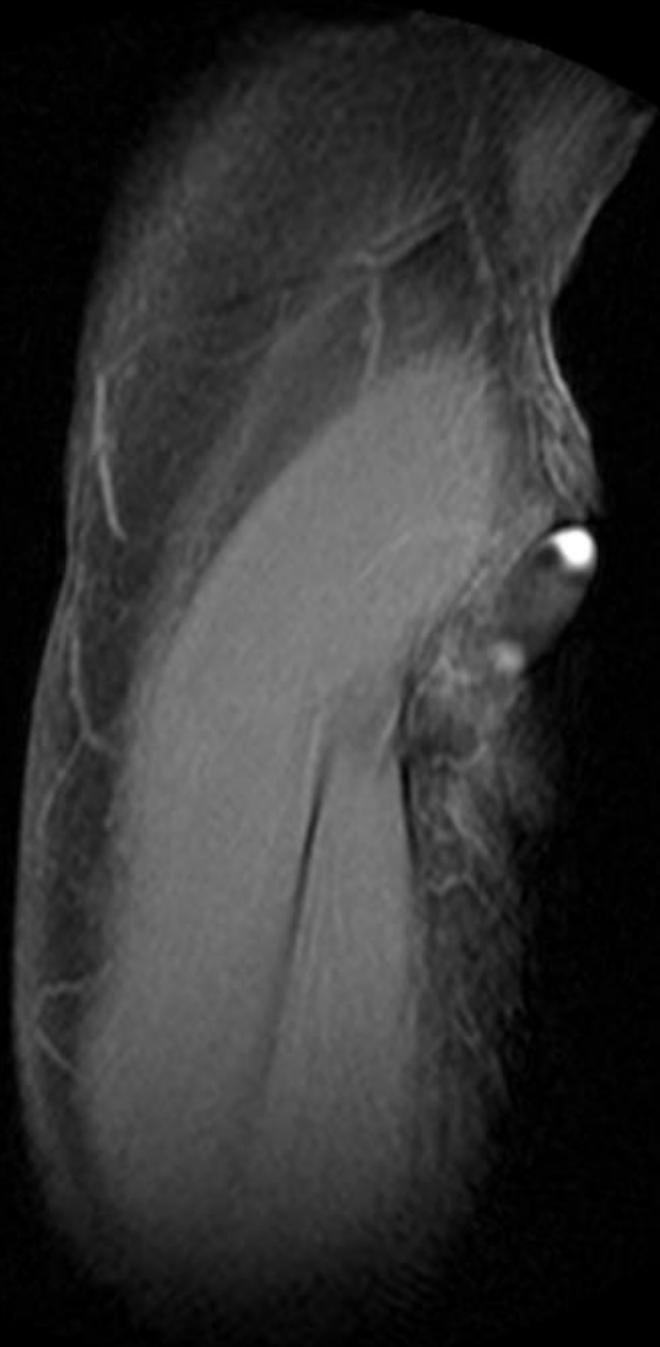

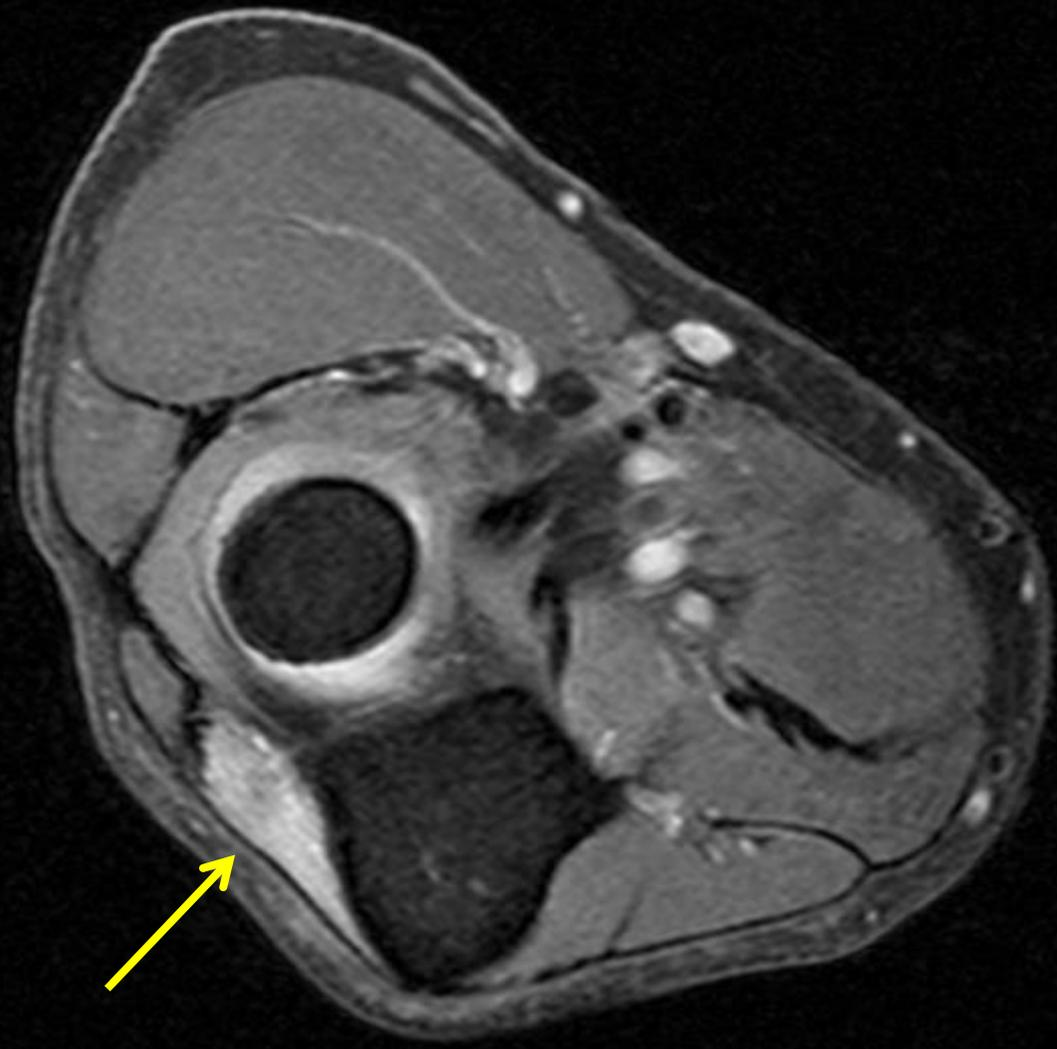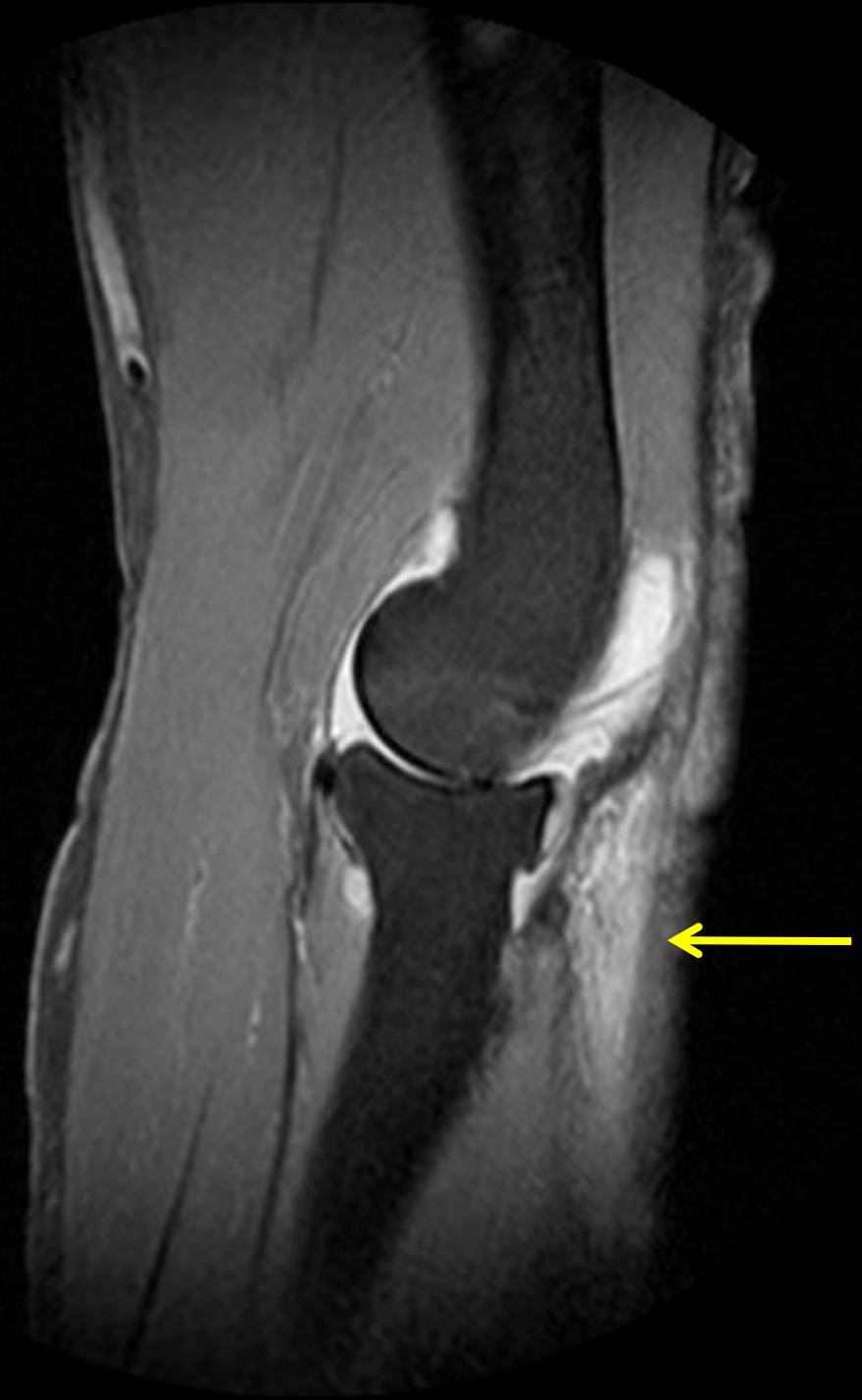

Anconeus muscle

- Small muscle in the posterolateral aspect of the elbow.
- Proximal attachment: lateral condyle of the humerus.
- Distal attachment: olecranon and proximal ulnar shaft.
- Functions as elbow stabilizer and ulnar abductor during pronation.
- Innervation: radial nerve (C7, C8, T1).

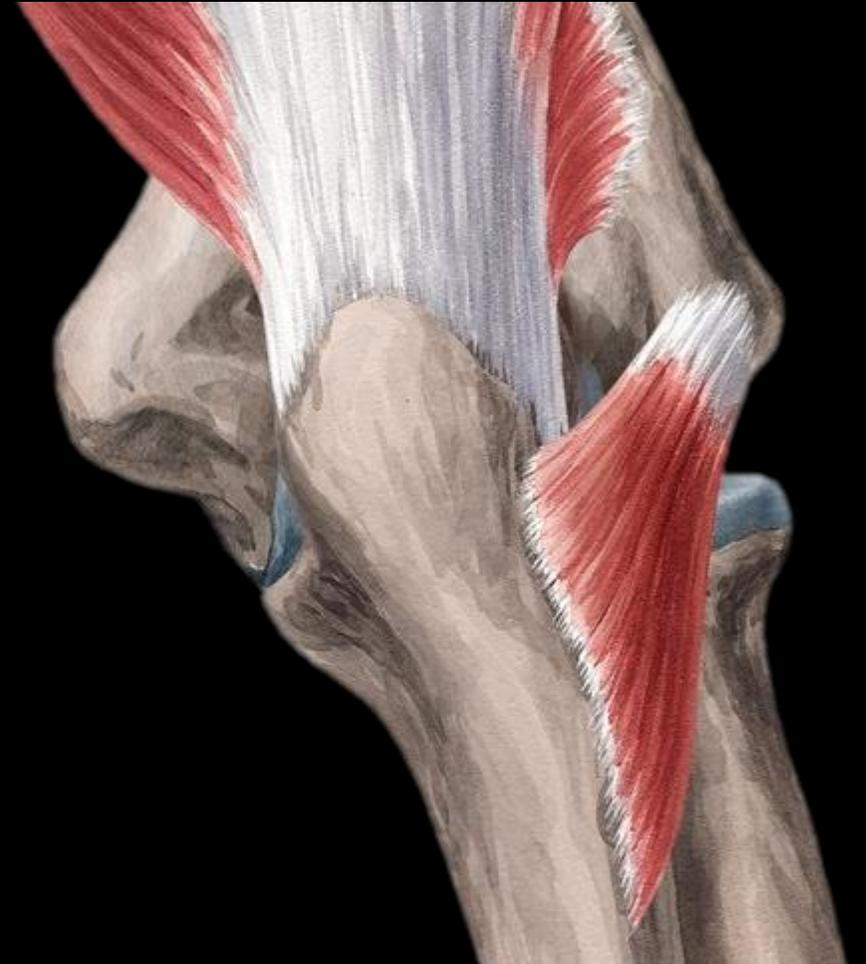

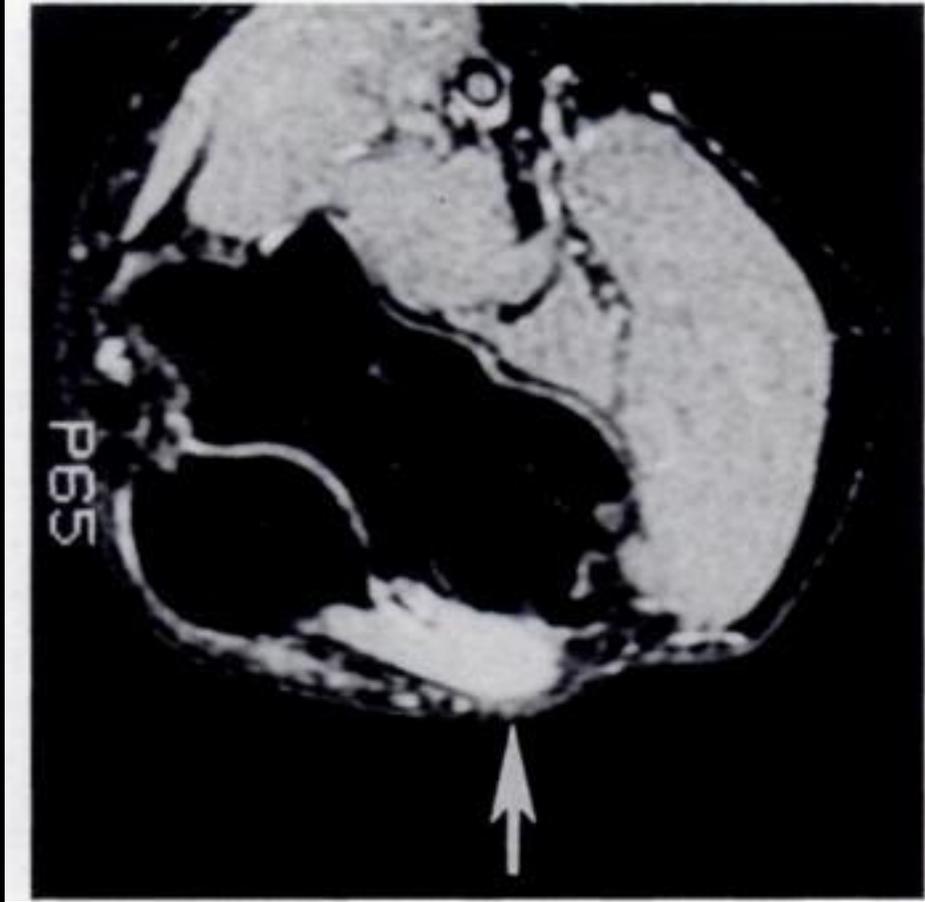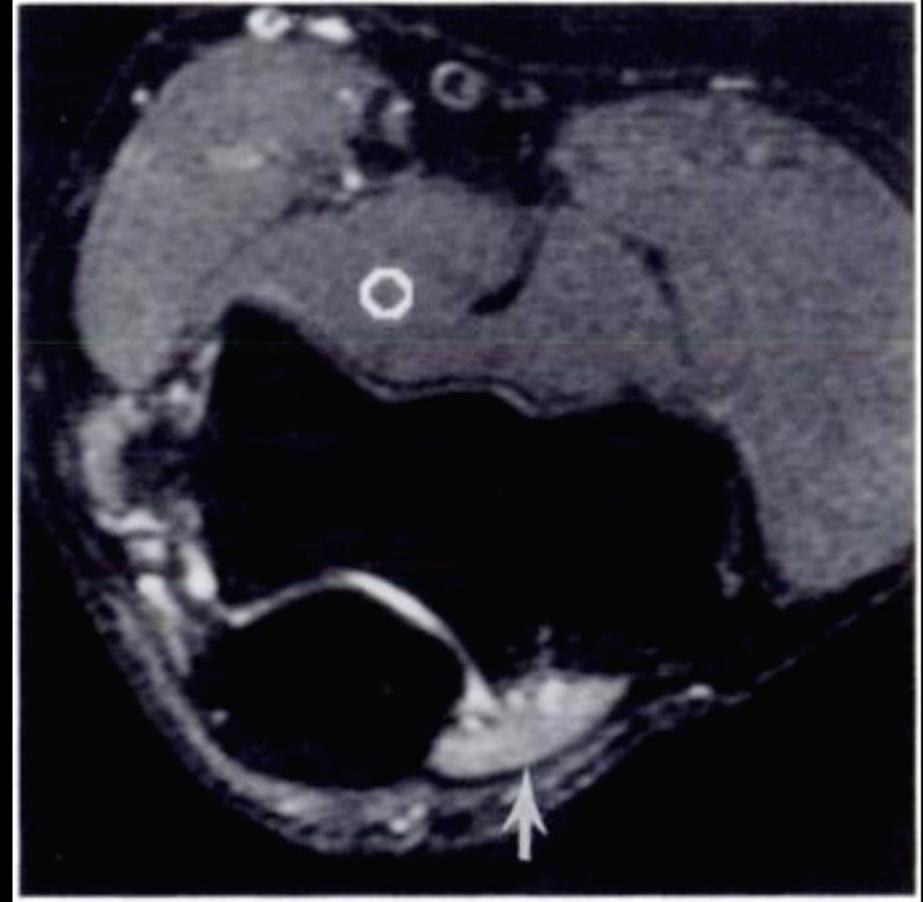

Branching off	Nerve	Supply
Upper third of upper arm	Posterior cutaneous nerve of arm (sensory)	Skin of lateral arm
Middle third of upper arm	Muscular rami (motor)	Triceps Anconeus
	Posterior cutaneous nerve of forearm (sensory)	Skin of posterior forearm
Lower third of upper arm	Muscular rami (motor)	Brachioradialis Extensor carpi radialis longus Extensor carpi radialis brevis (Brachialis)
Proximal forearm (elbow)	Superficial terminal branch (sensory) Deep terminal branch (motor)	Skin of radial dorsum of hand Supinator Extensor digitorum Extensor digiti minimi Extensor carpi ulnaris
	Posterior interosseous nerve (motor)	Abductor pollicis longus Extensor pollicis longus Extensor pollicis brevis Extensor indicis proprius
Distal forearm (wrist)	Superficial terminal branch dorsal digital nerves (sensory)	Skin of dorsal aspect of proximal and middle phalanges of 3½ radial digits

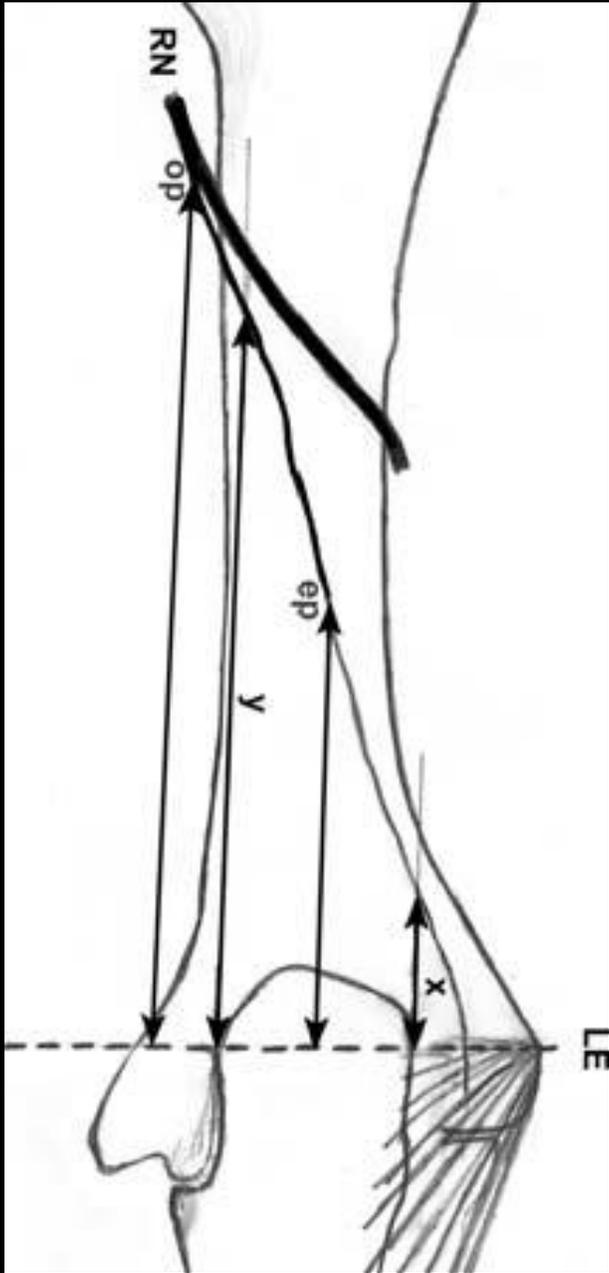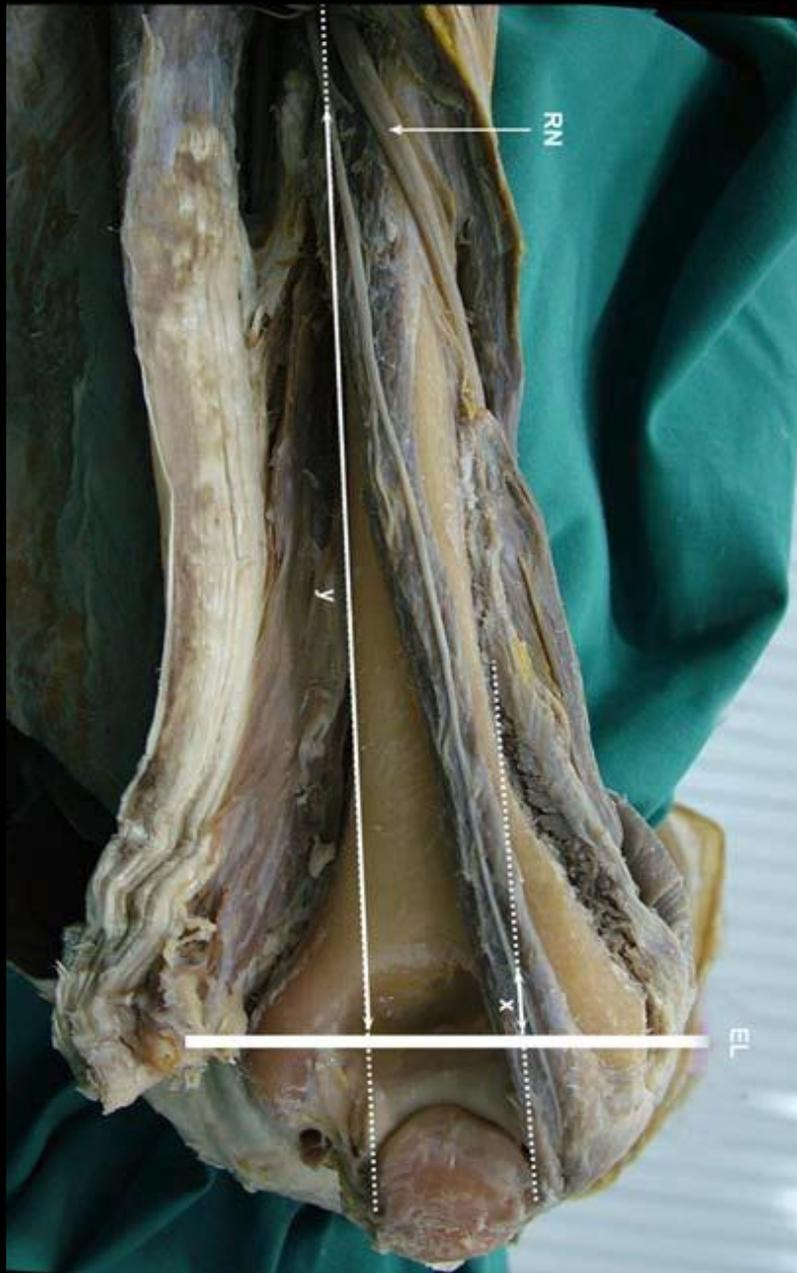

References

1. Coel M, Yamada CY, Ko J. MR imaging of patients with lateral epicondylitis of the elbow (tennis elbow): importance of increased signal of the anconeus muscle. *AJR* 1993; 161: 1019-1021.
2. “Anconeus.” <https://rad.washington.edu/muscle-atlas/anconeus> Accessed 05/08/2017.
3. Özer, H., Açar, H.İ., Cömert, A., Tekdemir, İ., Elhan, A., Turanlı, S., 2006. Course of the innervation supply of medial head of triceps muscle and anconeus muscle at the posterior aspect of humerus (anatomical study). *Archives of Orthopaedic and Trauma Surgery* 126, 549–553.